A. ECG in rest



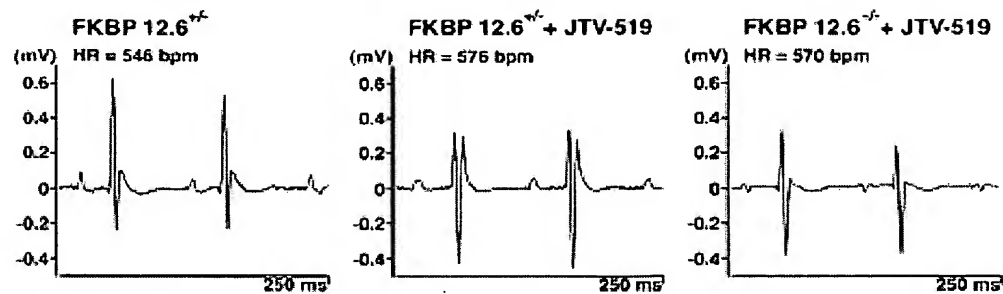

B. ECG following exercise + epinephrine



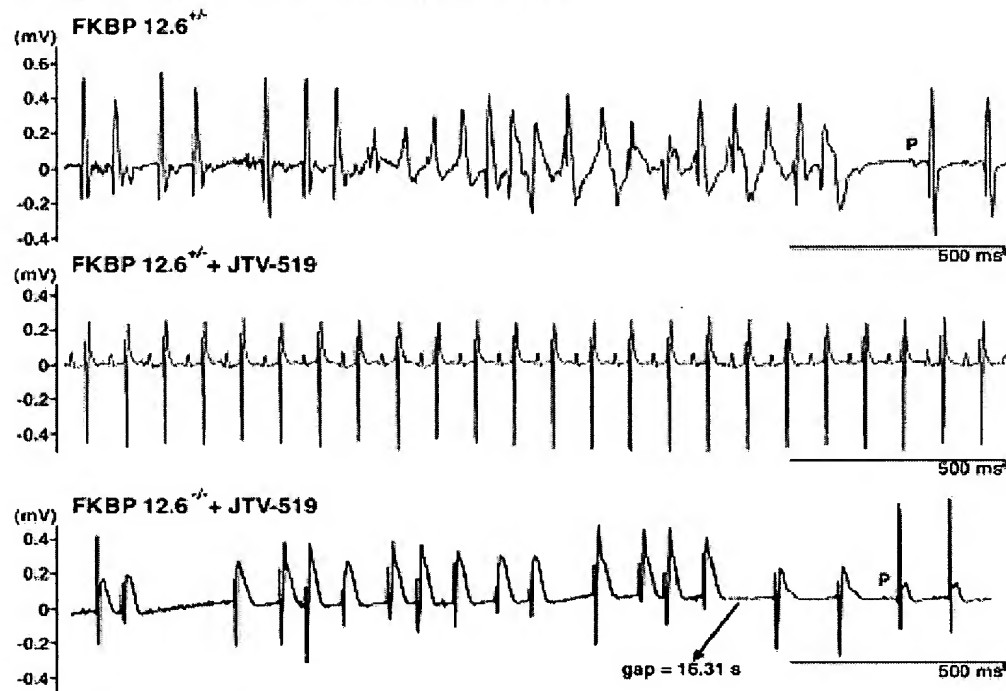

C. Sudden cardiac death



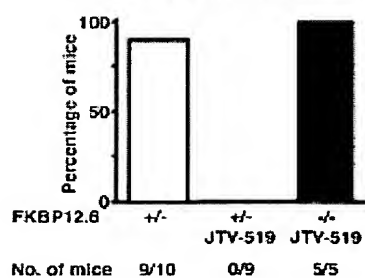

Sustained VT



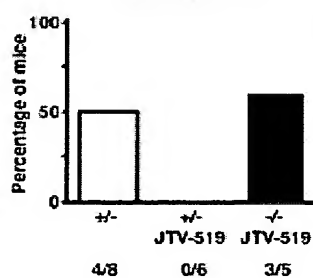

Non-sustained VT

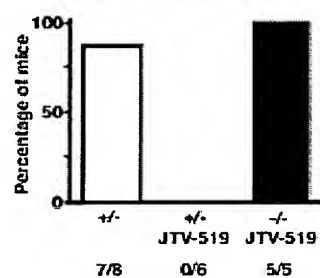

FIG. 1/14

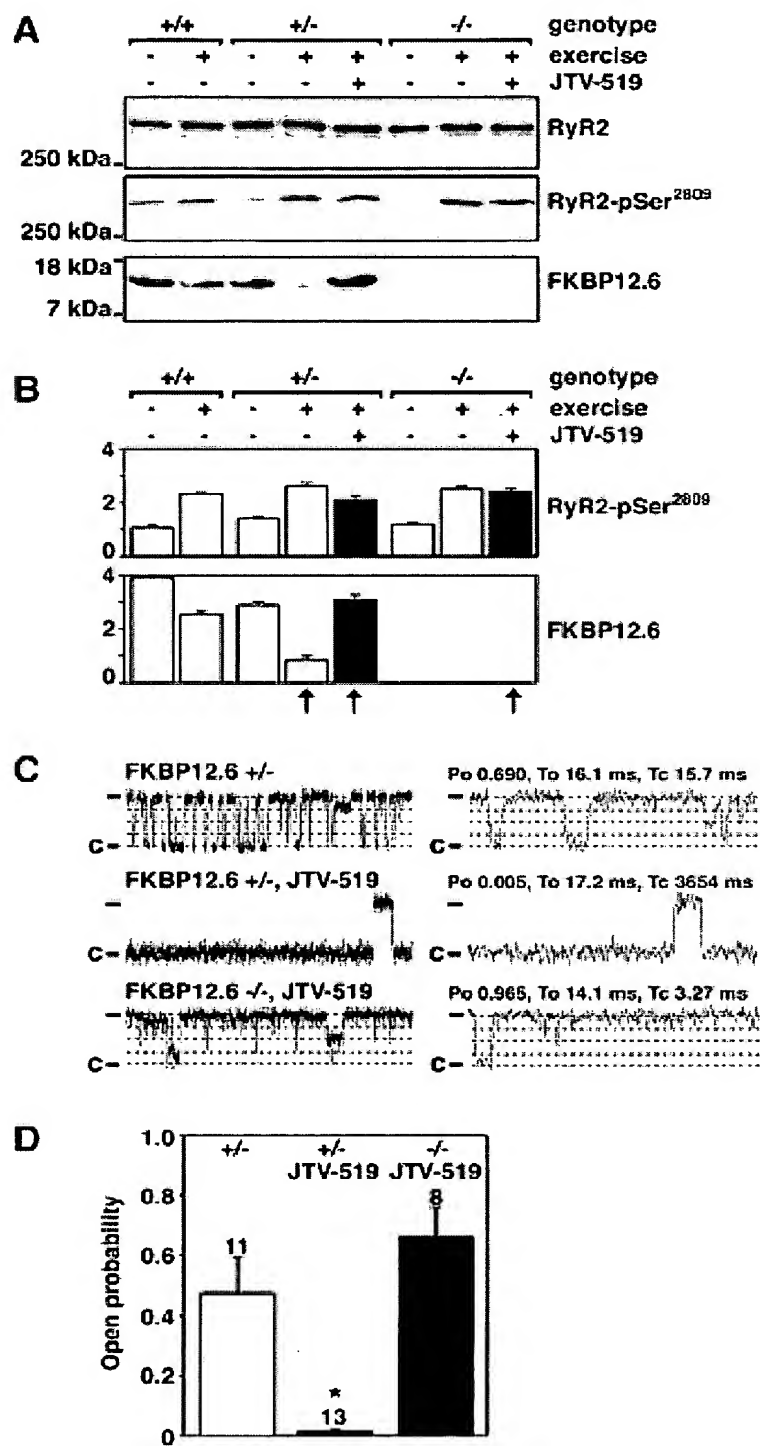

FIG. 2/14

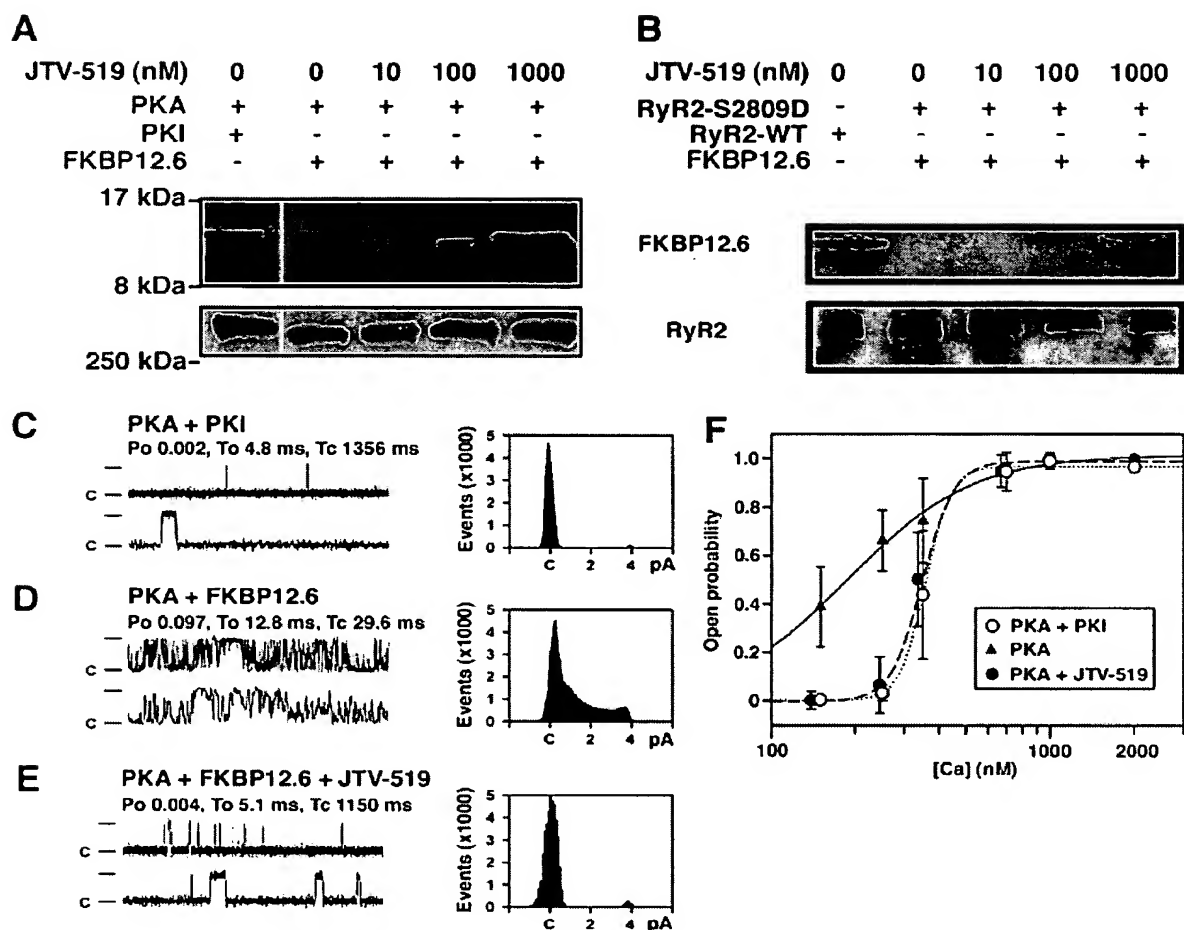

FIG. 3/14

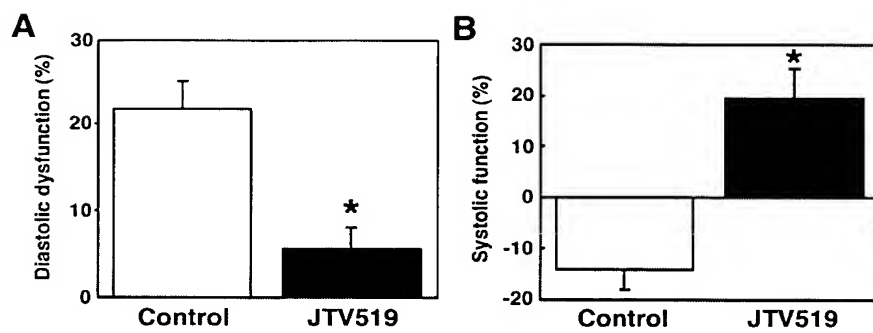

FIG. 4/14

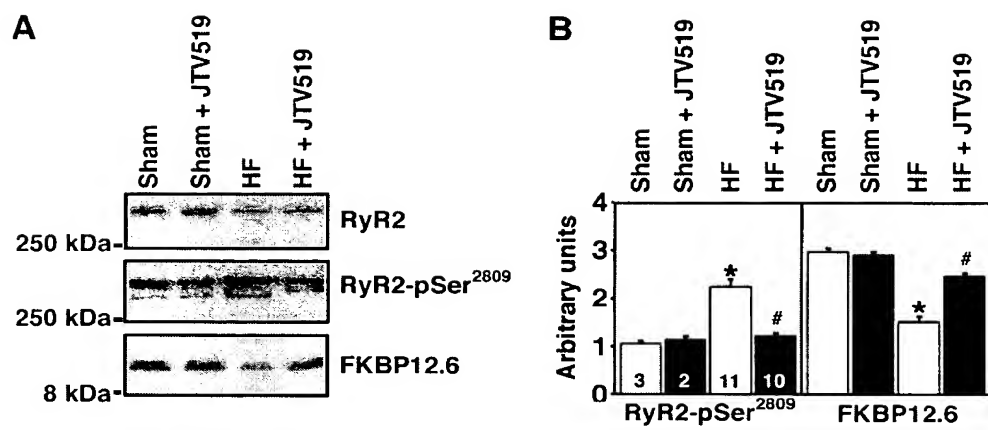

FIG. 5/14

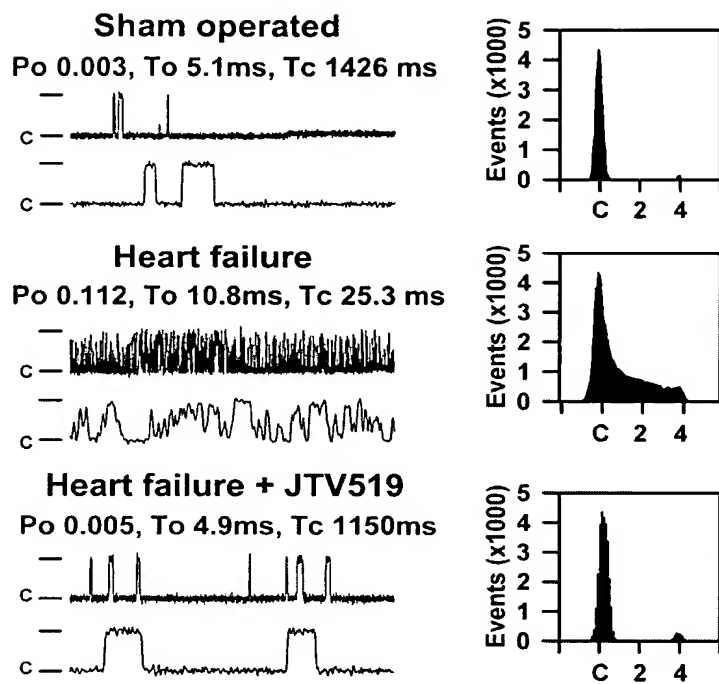

FIG. 6/14

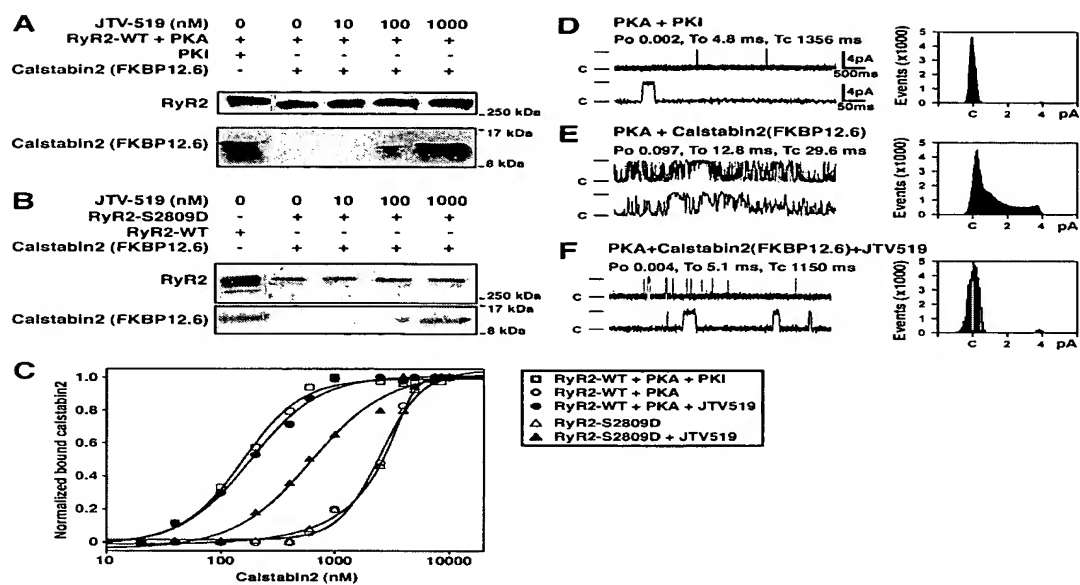

FIG. 7/14

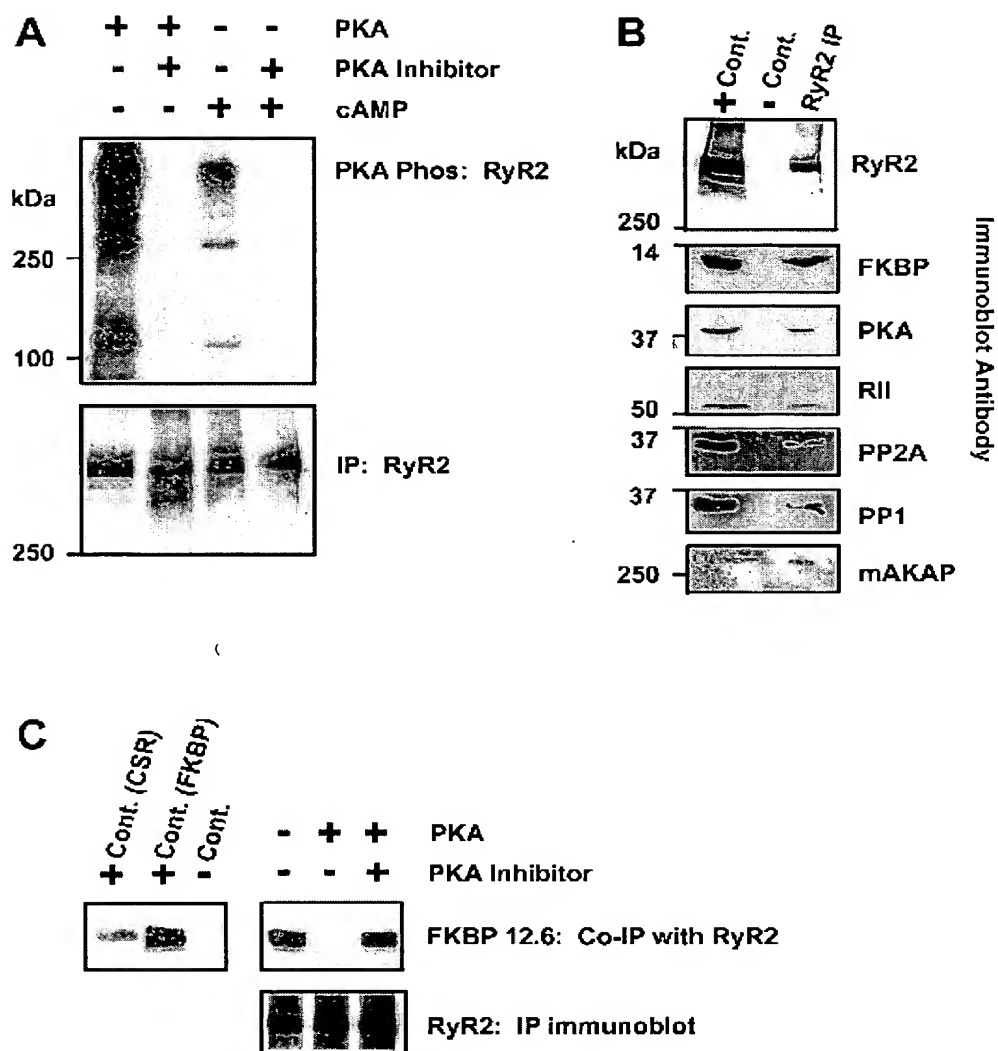

FIG. 8/14

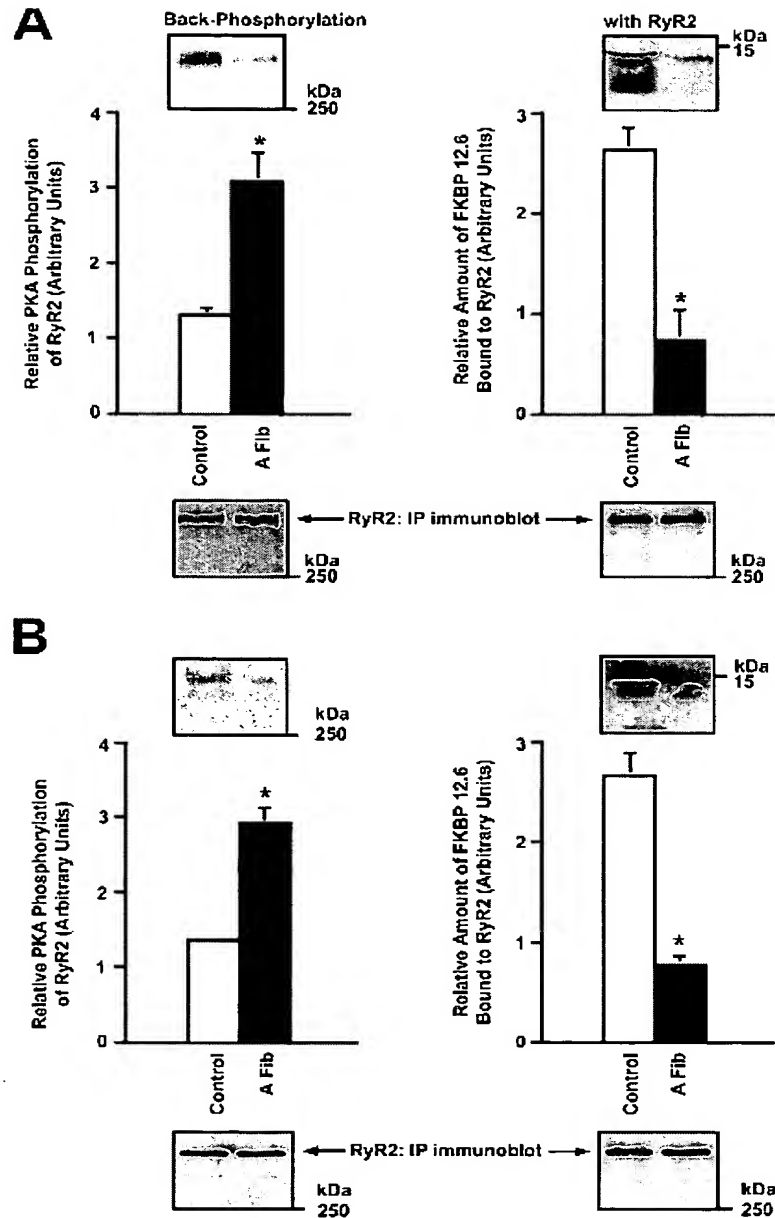

FIG. 9/14

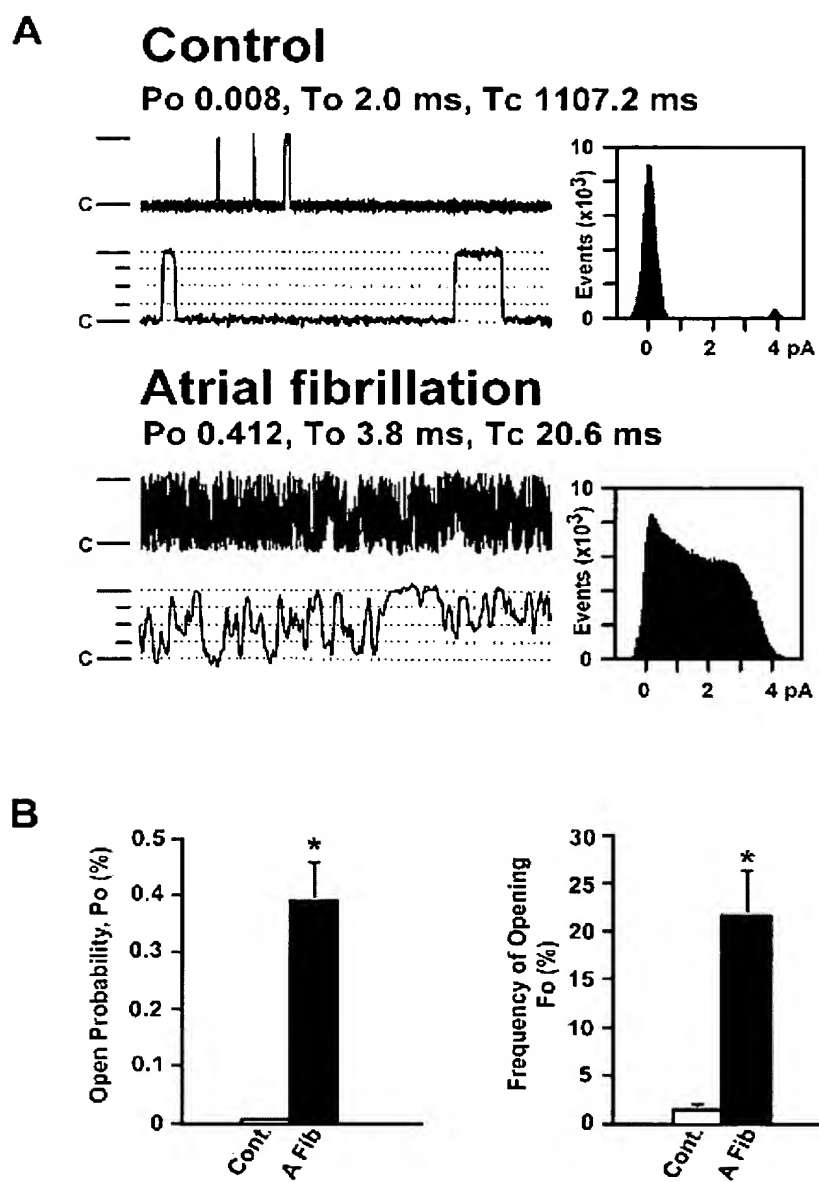

FIG. 10/14

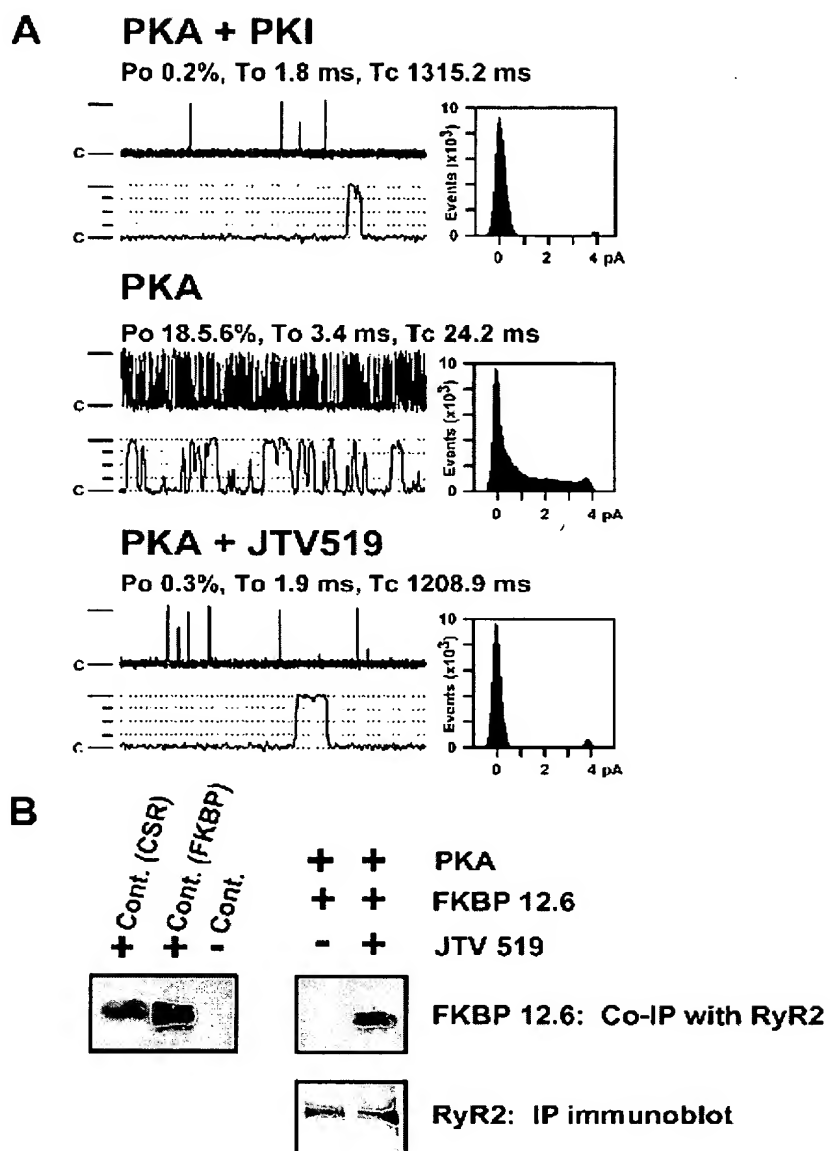

FIG. 11/14

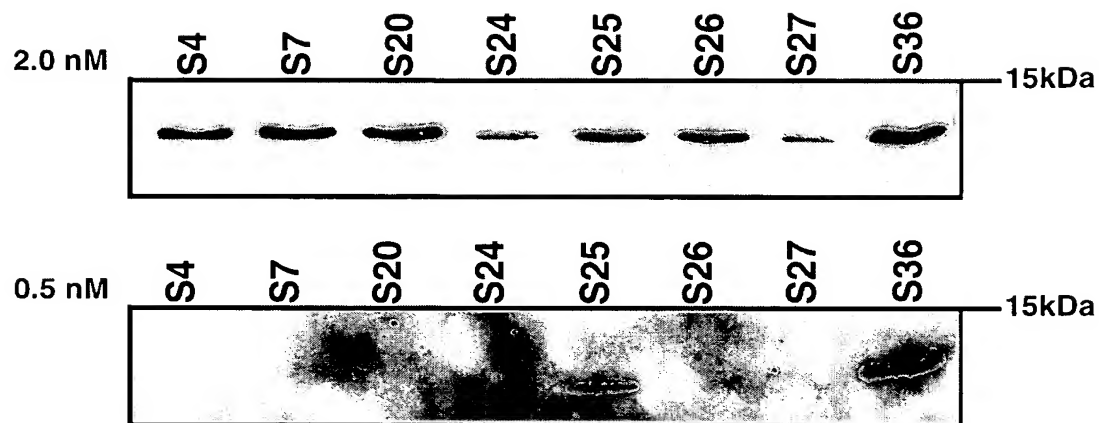

FIG. 12/14

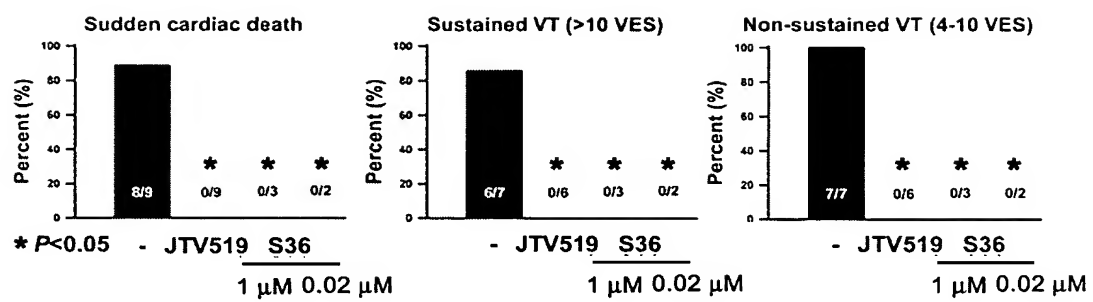

FIG. 13/14

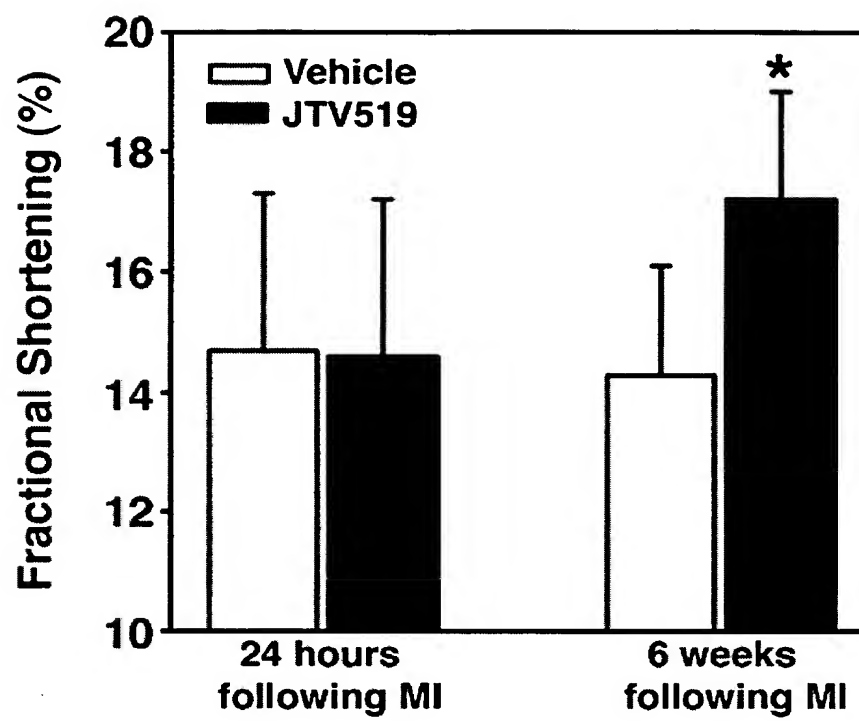

FIG. 14/14